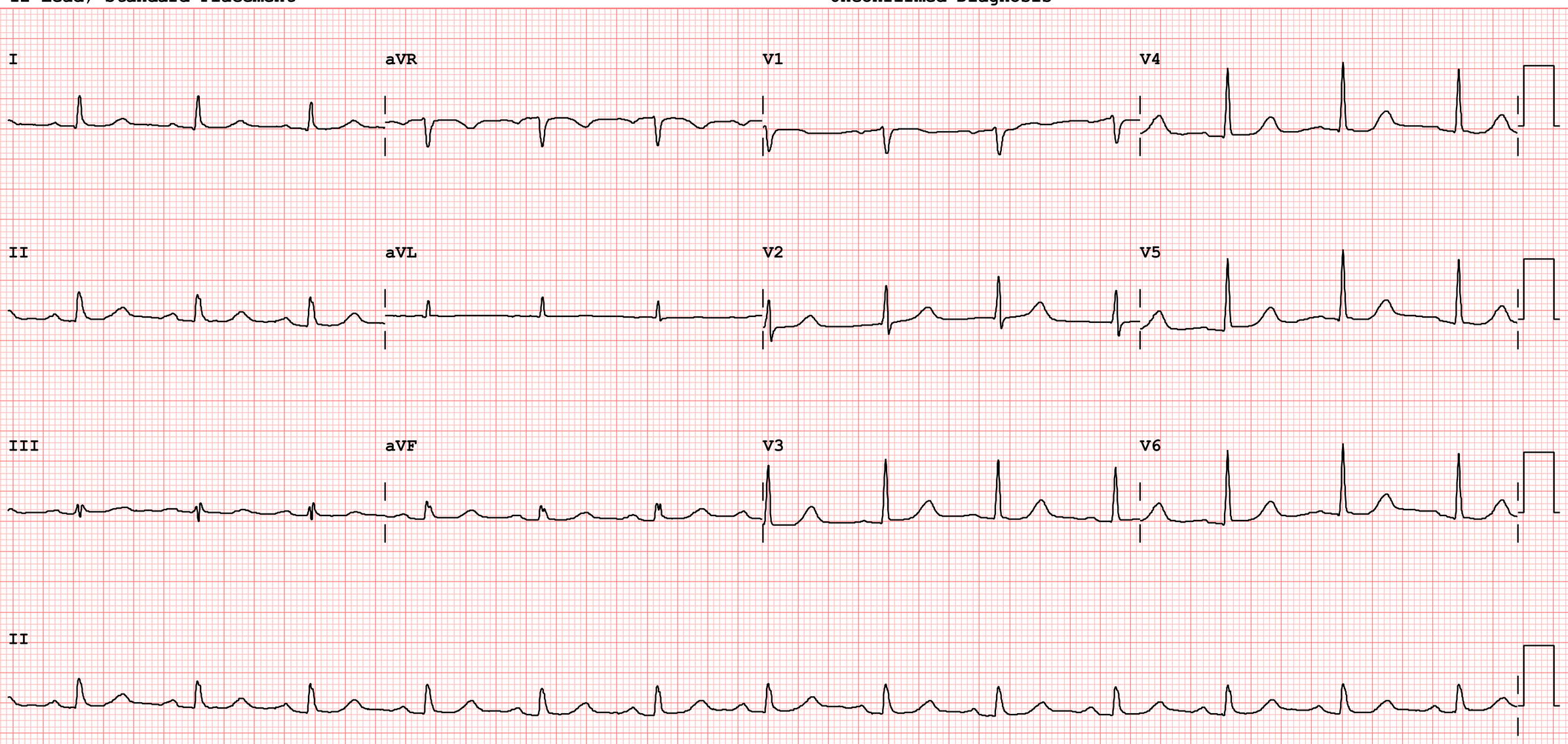
MUTHOJU SATHYANARAYANA 08/04/2024 17:24:53

73 Years Male SRINIVASA HEART CENTRE,HNK,WGL.

Rate	79	. SINUS RHYTHM	normal P axis, V-rate 50- 99
RR	759	. BORDERLINE LOW VOLTAGE, EXTREMITY LEADS	all extremity leads <0.6mV
PR	203	. ABNORMAL R-WAVE PROGRESSION, EARLY TRANSITION	QRS area>0 in V2
QRSD	94		
QT	411		
QTcB	472		
QTcF	451		
--AXIS--			
P	66		
QRS	47		
T	57		

- OTHERWISE NORMAL ECG -

12 Lead; Standard Placement Unconfirmed Diagnosis



Device: Speed: 25 mm/sec Limb: 10 mm/mV Chest: 10.0 mm/mV F 60~ 0.15-150 Hz 100B CL P?